Novel Presenilin 1 Mutations Associated With Early Onset of Dementia in a Family With Both Early-Onset and Late-Onset Alzheimer Disease

Gayatria Devi, MD; Alexandra Fotiou, MD; Darlene Jyrinji, MA; Benjamin Tycko, MD, PhD; Steve DeArmand, MD; Ekaterina Rogaeva, PhD; You-Quiang Song, PhD; Helena Medieros; Yan Liang, MD; Antonio Orlacchio, MD; Jennifer Williamson; Peter St George-Hyslop, MD, FRCPC; Richard Mayeux, MD, MSc

wo children of an adult with early-onset, autopsy-confirmed Alzheimer disease (AD) developed dementia in their late 20s and were subsequently found to have novel mutations in codon 434 of the presenilin 1 (*PS1*) gene on chromosome 14, a G-to-T substitution at nucleotide 1548 and a C-to-G substitution at nucleotide 1549. The younger of the 2 children had AD confirmed at postmortem examination. The disease course in these 3 individuals was characterized by cognitive and behavioral problems accompanied by myoclonus, seizures, and aphasia within 5 years after onset. Two grandparents had clinically diagnosed AD with stroke beginning at ages 78 and 66 years, but neither had a *PS1* mutation. No other living family member was demented, nor did any other family member have the *PS1* mutation. We conclude that the affected parent of the proband was a likely recent founder for these novel mutations in *PS1*. The family demonstrates the clinical and genetic heterogeneity of AD.

Mutations in 3 genes, the amyloid precursor protein (*APP*) gene on chromosome 21, the presenilin 1 (*PS1*) gene on chromosome 14, and the presenilin 2 (*PS2*) gene on chromosome 1, result in an autosomal dominant form of Alzheimer disease (AD), beginning as early as the third decade of life.¹ Together the *PS1* and *APP* mutations account for 71% of early-onset AD with nearly complete penetrance, but the results of a population-based study suggest that mutations in *PS1* may be the most common form of familial early-onset AD.²

We identified a family with both early- and late-onset AD. All living family members were examined by the same Arch Neurol. 2000;57:1454-1457

physician (G.D.) using a structured neurological examination and had been followed up for several years at the time of this report. The parent of the proband was dead at the time of the initial evaluation of the children, but the history and autopsy findings were obtained from the family and from an extensive review of medical records.

RESULTS

The proband (person IV:4 [Figure]), an electrician, developed progressive mood swings, depression, and apathy at age 29 years. He was unresponsive to antidepressant therapy. By age 30, this individual was misplacing things and repeating statements and could not function at work (eg, showing up at the wrong addresses and unable to follow job-site blueprints). Irritability and serious behavioral disturbances followed. Results of neuropsychological tests at age 31 revealed severe dementia with normal brain imaging. By age 33, dysarthria and aphasia had developed, and a positron emission tomographic scan was reported to show biparietal lobe hypometabolism. Donepe-

From the Taub Institute for Research on Alzheimer's Disease and the Aging Brain (Drs Devi, Tycko, and Mayeux and Ms Williamson), the Gertrude H. Sergievsky Center and the Departments of Pathology (Dr Tycko), Neurology (Ms Williamson and Dr Mayeux), Psychiatry (Dr Mayeux), and College of Physicians and Surgeons, Columbia University, New York, NY; the Long Island Alzheimer's Disease Assistence Center, Stony Brook, NY (Dr Fotiou); the University of Rochester, Department of Psychiatry, Rochester, NY (Dr Jyrinji); the Department of Pathology, University of California, San Francisco (Dr DeArmand); and the Department of Medicine (Division of Neurology), Toronto Western Hospital, and the Center for Research in Neurodegenerative Diseases, University of Toronto, Toronto, Ontario (Drs Rogaeva, Song, Liang, Orlacchio, and St George-Hyslop and Ms Medieros). Dr Devi is with the New York Memory and Health Aging Services and the Departments of Medicine (Division of Neurology) and Psychiatry, Lenox Hill Hospital, New York, NY.

PARTICIPANTS AND METHODS

Family members were examined in person and underwent neuropsychological testing. All affected individuals met the standard criteria for probable or possible AD.³

Deoxyribonucleic acid was extracted from peripheral blood lymphocytes of 10 family members. The apolipoprotein E (*APOE*) genotype was determined from genomic DNA, as described by Hixson and Vernier.⁴ Messenger RNA was isolated from lymphoblast cells using the RNeasy Mini Kit (Qiagen, Venlo, the Netherlands), and a first strand complementary DNA was synthesized using a Reverse Transcriptase– Polymerase Chain Reaction Kit (Stratagene, LaJolla, Calif). Mutations were sought in the open reading frames of the *PS1* gene as previously described.⁵

The presence of a GC-to-TG double substitution in codon 434 was confirmed in genomic DNA using intronic oligonucleotide primers flanking exon 12 (1706 [5'-GTCTTTCCCATCTTCTCCAC-3'] and 1707 [5'-GGATTCTAACCGCAAATAT-3']). Polymerase chain reaction amplification conditions were 300 ng of genomic DNA, 1.5-mmol/L magnesium chloride, 50 pmol of each primer, 2 U of Taq polymerase, and 250-µmol/L deoxynucleotide triphosphates in a final reaction volume of 50 µL. The polymerase chain reaction mix was cycled through 35 cycles at 94°C for 20 seconds, 62°C for 20 seconds, and 72°C for 20 seconds. To determine whether the mutations were in *cis*, ie, on the same chromosome (GC-to-TG), or in trans, ie, on different chromosomes (G-to-T and C-to-G), we cloned and sequenced 4 additional independent clones containing the exon 12 genomic polymerase chain reaction products from 1 affected family member using the TA cloning kit (Invitrogen, Carlsbad, Calif). These studies revealed only the presence of wild-type (GC) and double-mutant (TG) clones.

zil hydrochloride, 10 mg/d, was used for the treatment of the dementia, and paroxetine hydrochloride, 20 mg/d, was used for management of the behavioral problems. By age 34, myoclonus had developed and the aphasia had become more severe. Later, visual and auditory hallucinations occurred accompanied by physical aggression. At age 36, the first generalized tonic-clonic seizure occurred. One year later, the patient was found to be immobile, mute, and incontinent, and required institutionalization. The *APOE* genotype was $\epsilon 3/\epsilon 3$. Sequencing of the open reading frame of *PS1* revealed a GC-to-TG substitution at nucleotides 1548 and 1549 encoding codon 434. This mutation was not observed in any of the more than 100 control subjects.

The proband's parent (person III:5) developed mood swings at age 35 years with irrational behavior and impaired judgment. At age 38, this individual developed myoclonus, episodes of violent behavior, and generalized seizures. A computed tomographic scan was normal, but a pneumoencephalogram indicated both atrophy and hydrocephalus. At age 41, an electroencephalogram re-

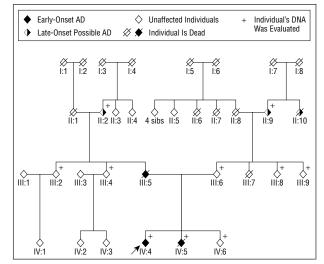

Pedigree of family. Person IV:4 is the proband (arrow). Person IV:4 and person IV:5, a younger sibling with autopsy-confirmed AD, were both carriers of the presenilin 1 (PS1) gene mutations. Person III:5 was the affected parent with autopsy-confirmed AD. Person III:6 was the other parent, who was unaffected. At the time of this analysis, grandparents II:2 and II:9 were alive and were diagnosed with possible AD as determined by clinical examination, but they do not have PS1 mutations. Grandparent II:1 died at age 85 years without dementia. Persons III:2 and III:4 were unaffected siblings of the affected parent (III:5) and did not have PS1 mutations. Persons III:8 and III:9 were unaffected siblings of the unaffected parent (III:6). None of these individuals had PS1 mutations. Person IV:6 is the youngest sibling of the proband, remained unaffected, and did not have PS1 mutations. The apolipoprotein E (APOE) genotypes and age at examination or death are provided in the text, if known. AD indicates Alzheimer disease; 4 sibs, no information available on these 4 siblings, who at the time of this report were still alive.

vealed a periodic pattern with spikes and slow waves. A clinical diagnosis of Creutzfeld-Jakob disease was made. Because of seizures, immobility, and deterioration in activities of daily living, the patient was institutionalized at age 42. Four years later, a persistent vegetative state developed, but the patient survived another 13 years before dying at age 59. Autopsy findings revealed amyloid angiopathy and widespread amyloid plaques in the cerebral cortex confirmed by amyloid β peptide immunostaining, consistent with published criteria for AD.^{6,7} Results of a screen for prion protein scrapie were negative, excluding prion disease. No frozen tissue specimen or blood sample was available for further analysis.

The proband's younger sibling (person IV:5) found it difficult to finish a book by age 27 years and began to forget appointments. By age 28, this individual could not use a calculator, and 3 years later developed aphasia, generalized seizures, and myoclonus. At age 32, this person could follow only simple commands. Rigidity in the right arm and leg and incontinence also developed. The APOE genotype was $\epsilon 3/\epsilon 3$. Results from the genotyping for PS1 revealed the same GC-to-TG substitution at nucleotides 1548 and 1549 encoding codon 434. This individual died 1 year later. Postmortem examination results showed numerous diffuse and neuritic plaques with a dense amyloid core throughout the neocortex. Neurofibrillary tangles and Hirano bodies were also abundant in the neocortex, and neuritic plaques and neurofibrillary tangles were found in the amygdala and nucleus basalis. Moderate cell loss and gliosis were evident in the hippocampus, amygdala, and nucleus basalis. A pathological diagnosis of AD was established.

At the time of this analysis, the proband's youngest sibling (person IV:6; age 29 years) had no symptoms. In a recent examination, this individual was found to be healthy, and the results of neuropsychological tests showed no evidence of cognitive or emotional dysfunction. The *APOE* genotype was $\epsilon 3/\epsilon 4$.

The proband's grandparent (person II:2) had persistent memory problems from age 78 years that became worse approximately 1 year after a stroke at age 79. This individual also had a history of hypertension, hypercholesterolemia, and a hip fracture at age 81. By age 82, difficulty with recent memory was apparent and assisted living was required. On examination, this individual was disoriented in regard to time and date and was unable to learn new material, but could eat, dress, and go to the bathroom independently. A diagnosis of possible AD with stroke was made based on the report of a magnetic resonance imaging scan that was said to have revealed "strokes." At the time of this analysis, this individual was alive at age 84, though both cognitive and functional deterioration had continued. The APOE genotype was $\epsilon 3/\epsilon 4$. Person II:1, the spouse of person II:2 and the parent of person III:5, had no history of dementia and died at age 85.

The proband's other living grandparent (person II:9) began to have impaired memory at age 66 years. By age 84, this individual was in a nursing home and was disoriented in regard to place and time; had poor recall, attention, and calculation; and needed assistance to dress and go to the bathroom. Examination showed left hemiparesis and peripheral sensory neuropathy. A clinical diagnosis of possible AD with stroke was made, and the *APOE* genotype was $\epsilon 2/\epsilon 3$. The spouse of this person (person II:8) died at age 35 years with no history of dementia.

Siblings of the affected parent (person III:5) examined with a standardized neurological, psychiatric, and neuropsychological battery of tests included persons III:2 (APOE $\epsilon 3/\epsilon 4$; age 65 years) and III:4 (APOE $\epsilon 3/\epsilon 3$; age 63 years). Person III:6 (APOE $\epsilon 3/\epsilon 3$; age 56 years) was the proband's unaffected parent, and persons III:8 (APOE $\epsilon 2/\epsilon 3$; age 59 years) and III:9 (APOE $\epsilon 3/\epsilon 3$; age 53 years) were the siblings of this individual. There was no evidence of significant cognitive deficit or neurological abnormalities in any of these individuals. Person II:10 had a history of dementia with stroke, but died at age 89 years. Person III:7 committed suicide at age 34 years and had a history of alcohol abuse, but there was no history of dementia. No other family members shown in the pedigree (Figure) were reported to have dementia prior to death.

COMMENT

This is one of many mutations in the *PS1* gene found in families with early-onset AD.⁸⁻²⁵ The family described herein demonstrates the genetic and clinical heterogeneity that characterizes AD. The living grandparents of the proband had late-onset AD complicated by stroke, while the proband, a sibling, and a parent developed AD earlier in life, most likely resulting from new, previ-

ously unidentified mutations in the *PS1* gene on chromosome 14.

We believe that the affected parent (person III:5) had a spontaneous mutation in the PS1 gene that was transmitted to 2 of the offspring. Neither grandparent had a similar early onset of disease, nor did either grandparent carry the mutation. The parents of the affected parent (person III:5) as well as their siblings lived into the eighth or ninth decade of life, making it unlikely that any of them had the mutation. Siblings of the proband's parents were also unaffected in the sixth and seventh decades of life and were noncarriers. The unaffected parent did not have the mutation. Though we did not sequence the gene in the parent of the proband, it is likely that this individual was the founder. The alternative explanations are unlikely, but they may include nonpaternity in the affected parent or new identical double mutations in the proband and sibling.

The presence of fluent aphasia, behavioral disturbance, myoclonus, and extrapyramidal signs occurring at various intervals during the course of disease in all 3 individuals who were carriers of the same double *PS1* mutation is not unusual. The survival time of the affected parent was extremely long, but 1 offspring of that individual (person IV:5) had a more typical disease course. Families with similar characteristics, early age at onset, and motor and behavioral manifestations have been previously reported.¹⁰⁻¹²

Despite being distinct from the immediate regulatory and coding regions of the gene encoding the APP, mutations in the PS1 gene can lead to cerebral amyloidogenesis and familial AD by promoting a relative overproduction of longer isoforms of the amyloid β peptide.26 Compared with sporadic disease, AD associated with PS1 mutations has been associated with higher amounts of amyloid β peptide deposition in the brain, with a disproportionate increase in species terminating at amino acid residue 42.27 The protease thought to be responsible for cleavage of the carboxyl terminus of the amyloid β peptide that resides in the intramembranous domain of the APP has been designated as γ -secretase. The PS1 gene appears to be closely associated with γ -secretase function.^{28,29} Wolfe et al³⁰ suggested that PS1 and γ -secretase might be the same protein. An alternative role has been proposed by Yu et al,³¹ who suggested an indirect role for PS1 in activating γ -secretase or in adapting substrates to γ-secretase.

Accepted for publication March 31, 2000.

This work was supported by grants AG15473 and AG08702 from the National Institutes of Health, Bethesda, Md, and by the Charles S. Robertson Memorial Gift for Alzheimer's Disease from the Banbury Fund, Cold Spring Harbor, NY. Support was also provided by the Medical Research Council of Canada, the Howard Hughes Medical Research Foundation (Dr St George-Hyslop), and the Peterborough-Burgess Fellowship (Dr Rogaeva), Toronto, Ontario.

Corresponding author: Richard Mayeux, MD, MSc, 630 W 168th St, Department of Neurology, Gertrude H. Sergievsky Center, Columbia University, New York, NY 10032 (e-mail: rpm@columbia.edu.).

1456

⁽REPRINTED) ARCH NEUROL/VOL 57, OCT 2000 WWW.ARCHNEUROL.COM

REFERENCES

- St. George-Hyslop PH. Molecular genetics of Alzheimer Disease. Semin Neurol. 1999;19:371-383.
- Campion D, Dumanchin C, Hannequin D, et al. Early-onset autosomal dominant Alzheimer disease: prevalence, genetic heterogeneity, and mutation spectrum. *Am J Hum Genet.* 1999;65:664-670.
- McKhann G, Drachman D, Folstein M, Katzman R, Price D, Stadlan EM. Clinical diagnosis of Alzheimer's disease: report of the NINCDS-ADRDA Work Group under the auspices of Department of Health and Human Services Task Force on Alzheimer's Disease. *Neurology*. 1984;34:939-944.
- Hixson JE, Vernier DT. Restriction isotyping of human apolipoprotein E by gene amplification and cleavage with Hhal. J Lipid Res. 1990;31:545-548.
- Sherrington R, Rogaev EI, Liang Y, et al. Cloning of a gene bearing missense mutations in early-onset familial Alzheimer's disease. *Nature*. 1995;375:754-760.
- Mirra SS. Neuropathological assessment of Alzheimer's disease: the experience of the Consortium to Establish a Registry for Alzheimer's Disease. *Int Psychogeriatr.* 1997;9:263-268; discussion, 269-272.
- Mirra SS. The CERAD neuropathology protocol and consensus recommendations for the postmortem diagnosis of Alzheimer's disease: a commentary. *Neurobiol Aging.* 1997;18(4 suppl):S91-S94.
- Axelman K, Basun H, Lannfelt L. Wide range of disease onset in a family with Alzheimer disease and a His163Tyr mutation in the presenilin-1 gene. *Arch Neurol.* 1998;55:698-702.
- Campion D, Brice A, Dumanchin C, et al. A novel presenilin 1 mutation resulting in familial Alzheimer's disease with an onset age of 29 years. *Neuroreport*. 1996; 7:1582-1584.
- Ezquerra M, Carnero C, Blesa R, Gelpi JL, Ballesta F, Oliva R. A presenilin 1 mutation (Ser169Pro) associated with early-onset AD and myoclonic seizures. *Neurology.* 1999;52:566-570.
- Gustafson L, Brun A, Englund E, et al. A 50-year perspective of a family with chromosome-14-linked Alzheimer's disease. *Hum Genet.* 1998;102:253-257.
- Harvey RJ, Ellison D, Hardy J, et al. Chromosome 14 familial Alzheimer's disease: the clinical and neuropathological characteristics of a family with a leucine—serine (L250S) substitution at codon 250 of the presenilin 1 gene. *J Neurol Neurosurg Psychiatry.* 1998;64:44-49.
- Hull M, Fiebich BL, Dykierek P, et al. Early-onset Alzheimer's disease due to mutations of the presenilin-1 gene on chromosome 14: a 7-year follow-up of a patient with a mutation at codon 139. *Eur Arch Psychiatry Clin Neurosci.* 1998; 248:123-129.
- Ikeda M, Sharma V, Sumi SM, et al. The clinical phenotype of two missense mutations in the presenilin I gene in Japanese patients. *Ann Neurol*. 1996;40:912-917.
- Kamino K, Sato S, Sakaki Y, et al. Three different mutations of presenilin 1 gene in early-onset Alzheimer's disease families. *Neurosci Lett.* 1996;208:195-198.
- Kowalska A, Florczak J, Pruchnik-Wolinska D, Hertmanowska H, Wender M. Screening for presenilin-1 gene mutations by PCR-SSCP analysis in patients with early-onset Alzheimer's disease. *Folia Neuropathol.* 1998;36:32-37.
- 17. Morelli L, Prat MI, Levy E, Mangone CA, Castano EM. Presenilin 1 Met146Leu

variant due to an A→T transversion in an early-onset familial Alzheimer's disease pedigree from Argentina. *Clin Genet.* 1998;53:469-473.

- Murayama O, Murayama M, Honda T, Sun X, Nihonmatsu N, Takashima A. Twentynine missense mutations linked with familial Alzheimer's disease alter the processing of presenilin 1. *Prog Neuropsychopharmacol Biol Psychiatry*. 1999;23: 905-913.
- Palmer MS, Beck JA, Campbell TA, et al. Pathogenic presenilin 1 mutations (P436S & I143F) in early-onset Alzheimer's disease in the UK [mutations in brief No. 223]. *Hum Mutat* [serial online]. 1999;13:256. Available at: http://www3.interscience .wiley.com/cgi-bin/abstract/60000121/START. Accessibility verified July 19, 2000.
- Poorkaj P, Sharma V, Anderson L, et al. Missense mutations in the chromosome 14 familial Alzheimer's disease presenilin 1 gene. *Hum Mutat.* 1998;11: 216-221.
- Ramirez-Duenas MG, Rogaeva EA, Leal CA, et al. A novel Leu171Pro mutation in presenilin-1 gene in a Mexican family with early onset Alzheimer disease. *Ann Genet.* 1998;41:149-153.
- Romero I, Jorgensen P, Bolwig G, et al. A presenilin-1 Thr116Asn substitution in a family with early-onset Alzheimer's disease. *Neuroreport*. 1999;10:2255-2260.
- Smith MJ, Gardner RJ, Knight MA, et al. Early-onset Alzheimer's disease caused by a novel mutation at codon 219 of the presenilin-1 gene. *Neuroreport*. 1999; 10:503-507.
- Sugiyama N, Suzuki K, Matsumura T, et al. A novel missense mutation (G209R) in exon 8 of the presenilin 1 gene in a Japanese family with presenile familial Alzheimer's disease [mutation in brief No. 254]. *Hum Mutat* [serial online]. 1999;14:90. Available at: http://www3.interscience.wiley.com/cgi-bin/abstract/60000121 /START. Accessibility verified July 19, 2000.
- Wisniewski T, Dowjat WK, Buxbaum JD, et al. A novel Polish presenilin-1 mutation (*P117L*) is associated with familial Alzheimer's disease and leads to death as early as the age of 28 years. *Neuroreport*. 1998;9:217-221.
- Citron M, Westaway D, Xia W, et al. Mutant presenilins of Alzheimer's disease increase production of 42-residue amyloid beta-protein in both transfected cells and transgenic mice. *Nat Med.* 1997;3:67-72.
- Gomez-Isla T, Growdon WB, McNamara MJ, et al. The impact of different presenilin 1 and presenilin 2 mutations on amyloid deposition, neurofibrillary changes and neuronal loss in the familial Alzheimer's disease brain: evidence for other phenotype-modifying factors. *Brain.* 1999;122:1709-1719.
- Annaert WG, Levesque L, Craessaerts K, et al. Presenilin 1 controls gammasecretase processing of amyloid precursor protein in pre-golgi compartments of hippocampal neurons. J Cell Biol. 1999;147:277-294.
- De Strooper B, Annaert W, Cupers P, et al. A presenilin-1-dependent gammasecretase-like protease mediates release of Notch intracellular domain. *Nature*. 1999;398:518-522.
- Wolfe MS, Xia W, Ostaszewski BL, Diehl TS, Kimberly WT, Selkoe DJ. Two transmembrane aspartates in presenilin-1 required for presenilin endoproteolysis and gamma-secretase activity. *Nature*. 1999;398:513-517.
- 31. Yu G, Chen F, Nishimura M, et al. Mutation of conserved aspartates affect maturation of both aspartate-mutant and endogenous presenilin 1 and presenilin 2 complexes. *J Biol Chem.* In press. Preprint available at: http://www.jbc.org/cgi/reprint/M002982200v1. Accessibility verified August 16, 2000.